Tecido muscular estriado esquelético



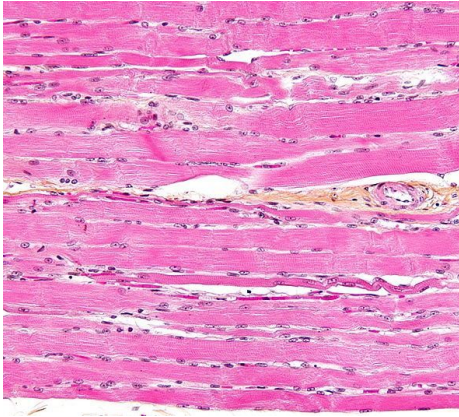

Tecido muscular liso ou visceral



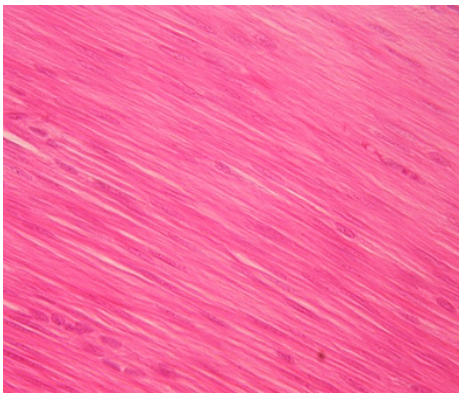

Tecido muscular estriado cardíaco

